

Suspected Postpartum Haemolytic-Uraemic Syndrome in A Cow

Arif KURTDEDE* 

Ali Haydar KIRMIZIGÜL**

* Department of Internal Medicine, Faculty of Veterinary Medicine, University of Ankara, Dışkapı-Ankara, TÜRKİYE

** Department of Internal Medicine, Faculty of Veterinary Medicine, University of Kafkas, Kars, TÜRKİYE

Yayın Kodu (Article Code): 2008/45-G

Summary

A 6-year-old Holstein cow suffering from epistaxis, ecchymoses on the sclera, purulent vaginal discharge and pale mucous membranes one month after parturition was referred for examination. Clinical, hemathologic and biochemical findings, including anaemia, haemolysis, thrombocytopenia, azotaemia and tendency to bleed led us to suspect the case of being haemolytic-uraemic syndrome. The treatment was initiated immediately and the animal completely recovered in a week but scleral echimose disappeared after one month.

Keywords: *Hemolytic-uremic syndrome, Cattle*

Bir İnekte Postpartum Hemolitik-Üremik Sendrom Şüphesi

Özet

Doğumdan 1 ay sonra başlayan, epistaksis, siklerada ekimoz, purulent vaginal akıntı ve mukozalarda solgunluk şikayetleri olan, 6 yaşında Holstein bir inek muayeneye getirildi. Klinik, hematolojik ve biyokimyasal bulgular olarak; anemi, hemoliz, trombositopeni, azotemi ve kanama eğiliminin olması nedeniyle olguda hemolitik-üremik sendromdan şüphelenildi. Tedaviye hemen başlandı ve hasta bir haftada tamamen iyileşti. Fakat skleral ekimoz bir ayda düzeldi.

Anahtar sözcükler: *Hemolitik-üremik sendrom, Sığır*



İletişim (Correspondence)



+90 312 317 03 15



arif.kurtdede@veterinary.ankara.edu.tr

INTRODUCTION

Hemolytic uraemic syndrome (HUS) is an acute illness characterized by clinical triad of acute renal insufficiency, microangiopathic hemolytic anemia and thrombocytopenia without any apparent cause ¹⁻⁴. HUS in cattle had been diagnosed based on the clinicopathologic findings ⁵ and a report of 6 calves with suspected HUS ⁶.

This communication aims to report HUS, a rarely determined disease of cattle, presumptively diagnosed based on clinical, hematological and biochemical findings.

CASE REPORT

A 6-year-old Holstein cow was referred to the Large Animal Clinic of the Faculty of Veterinary Medicine, University of Ankara, for evaluation of anorexia, weakness, purulent vaginal discharge, decrease in milk production and epistaxis one month after parturition.

At the time of admission, the cow's rectal temperature was 39.5°C, pulse rate was 96/min, and respiratory rate was 30/min. Epistaxis, pale mucous membranes, ecchymoses on the sclera (*Fig 1*) and purulent vaginal discharge were evident. Rumen contractions were weak and infrequent. Feces were reddish brown in colour. Rectal palpation revealed subinvolution of uterus.

Hemathologic and biochemical findings at admission, included anemia (RBC $3.6 \times 10^6/\mu\text{L}$, Hb 7 g/dl, PCV 20%), leucocytosis (WBC $19.3 \times 10^3/\mu\text{L}$)



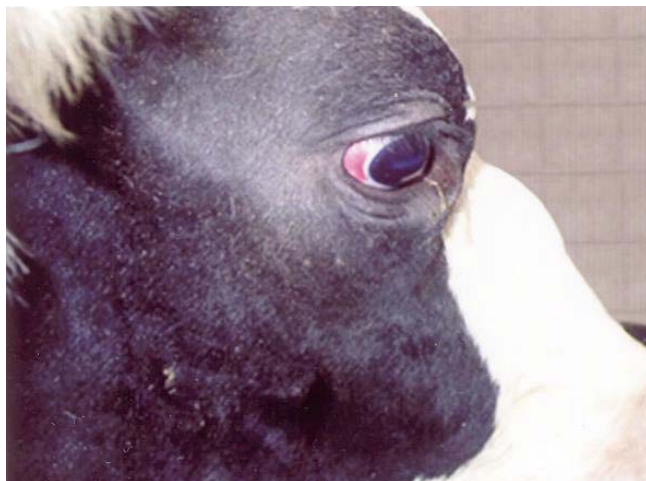

Fig 1: Ecchymoses on the sclera
Şekil 1: Sklerada ekimoz

and thrombocytopenia ($50 \times 10^3/\mu\text{L}$), azotemia (creatinine 4.4 mg/dl, BUN 88 mg/dl), hypocalcemia (6 mg/dl), and increased GGT (64 U/L), CPK (644 U/L), LDH (3645 U/L), ALT (230 U/L) and total bilirubin (1.2 mg/dl). The other biochemical values were 75 U/L for AST, 98 mg/dl for glucose, 6.7 mg/dl for total protein, 0.5 mg/dl for direct bilirubin, 139 mmol/L for Na, 94 mmol/L for Cl and 2.6 mmol/L for K. Urine analysis revealed proteinuria, low density (1008), abundant leucocyte and renal epithelial cells.

Based on the clinical and laboratory findings, at admission including anemia, thrombocytopenia and marked azotemia. The case was suspected as HUS.

The cow was treated with Calcium glyconate (25%, 250 ml, IV), NaCl (0.9%, 2 L, IV), and Dextrose (10%, 1 L, IV). Furthermore, penicillin and streptomycin combination and vitamin K, and vitamin B complexes were given. Cow completely healed in a week after treatment. However, scleral echimose disappeared one month after the treatment.

DISCUSSION

In our case, purulent vaginal discharge and subinvolution of the uterus one month after parturition indicated uterine infection resulting in hemolysis and azotemia. Our findings regarding hemolytic uremic- syndrome are in agreement with Robby et al.⁵ and Valli and McSherry ⁶. This syndrome may develop endothelial injury due to causative agent like viral and bacterial infection, autoimmune disease and antiphospholipid antibody disease, intake of certain medicines (e.g., anti cancer drugs) and pregnancy as well as idiopathic causes ^{7,8}.

Although the primarily affected internal organs in hemolytic-uremic syndrome cases are the kidneys, other internal organs may also be affected ⁵. The association of increase in liver enzymes and in CPK and LDH with increase of serum urea and creatinin values reveals liver failure and myocarditis, respectively ⁵. According to the laboratory results kidney, liver and myocardium were the possible affected organs in our case.

Although the pathogenesis of hemolytic uremic- syndrome is not clearly understood, disseminated intravascular coagulation is thought to play a primary role in hemolytic uremic-syndrome. In this case, azotemia, abundant leucocytes and protein in urine revealed that the primarily affected internal organs would be the kidneys, and the occurring case following parturition, anemia, thrombocytopenia and the tendency to bleed led to the conclusion of the case being suspected hemolytic uremic-syndrome.

REFERENCES

1. **Hollenbeck M, Kutkuhn B, Aul C, Leschke M, Willers R, Grabensee B:** Haemolytic-uraemic syndrome and thrombotic-thrombocytopenic purpura in adults: clinical findings and prognostic factors for death and end-stage renal disease. *Nephrol Dial Transplant*, 13, 76-81, 1998.
2. **Ruggenti P, Noris M, Remuzzi G:** Thrombotic microangiopathy, hemolytic uremic syndrome, and thrombotic thrombocytopenic purpura. *Kidney Int*, 60, 831-846, 2001.
3. **Sens YA, Miorin LA, Silva HG, Malheiros DM, Filho DM, Jabur P:** Acute renal failure due to hemolytic uremic syndrome in adult patients. *Ren Fail*, 19, 279-282, 1997.
4. **Zipfel PF:** Hemolytic-uremic syndrome: how do factor H mutants mediate endothelial damage. *Trends Immunol*, 22, 345-347, 2001.
5. **Robby KAW, Bloom JC, Becht JL:** Postpartum hemolytic-uremic syndrome in a cow. *J Am Vet Med Assoc*, 190, 187-190, 1987.
6. **Valli VEO, McSherry BJ:** The hemolytic-uremic syndrome in calves. *Bull Am Soc Vet Clin Pathol*, 2, 26-27, 1973.
7. **Gherman RB, Tramont J, Connito DJ:** Postpartum hemolytic-uremic syndrome associated with lupus anticoagulant. *J Reprod Med*, 44, 471-474, 1999.
8. **Takahashi Y, Imai A, Hayasaki Y, Kawabata I, Tamaya T:** Postpartum microangiopathic hemolytic anemia: Cases of succesful and dismal outcome assisted with plasma therapy. *Eur J Obstet Gynecol Reprod Biol*, 89, 213-215, 2000.